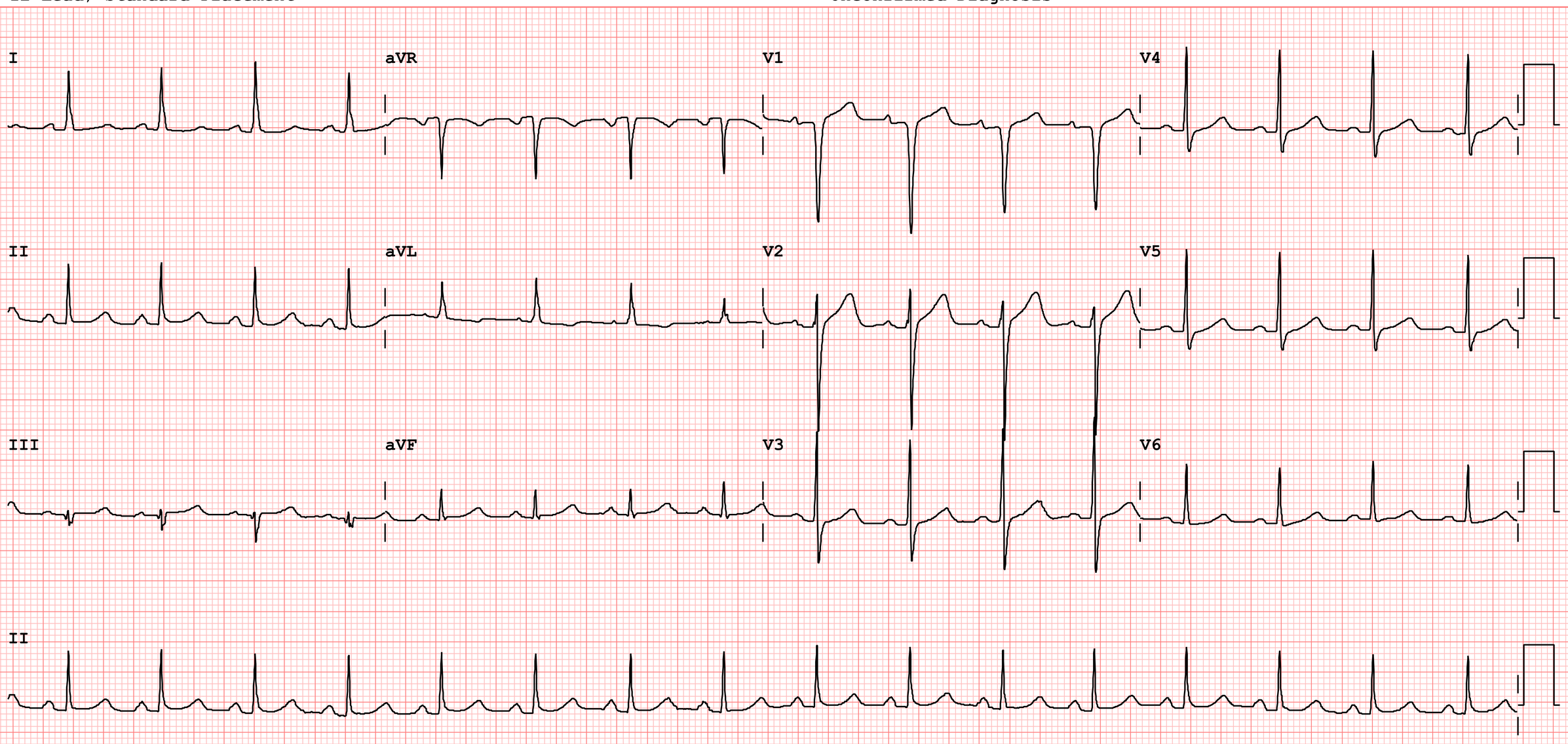
ROMPIKUNTLA KAMALA 18/06/2021 10:56:03

56 Years Female SRINIVASA HEART CENTRE,HNK,WGL.

Rate	97	. SINUS RHYTHM.....normal P axis, V-rate 50- 99
RR	619	. BORDERLINE REPOLARIZATION ABNORMALITY.....ST dep & abnormal T
PR	144	. BORDERLINE ST ELEVATION, ANTERIOR LEADS.....ST >0.15mV in V1-V4
QRSD	95	. BASELINE WANDER IN LEAD(S) V3,V5,V6
QT	350	
QTcB	445	
QTcF	411	
--AXIS--		
P	53	
QRS	19	
T	75	

- BORDERLINE ECG -

12 Lead; Standard Placement Unconfirmed Diagnosis



Device: Speed: 25 mm/sec Limb: 10 mm/mV Chest: 10.0 mm/mV F 60~ 0.15-150 Hz 100B CL P?